

Digital Motion X-ray Right Shoulder

1. In the A-P neutral view of the right shoulder: Shows the acromioclavicular joint separated, with the clavicle being displaced superiorly.



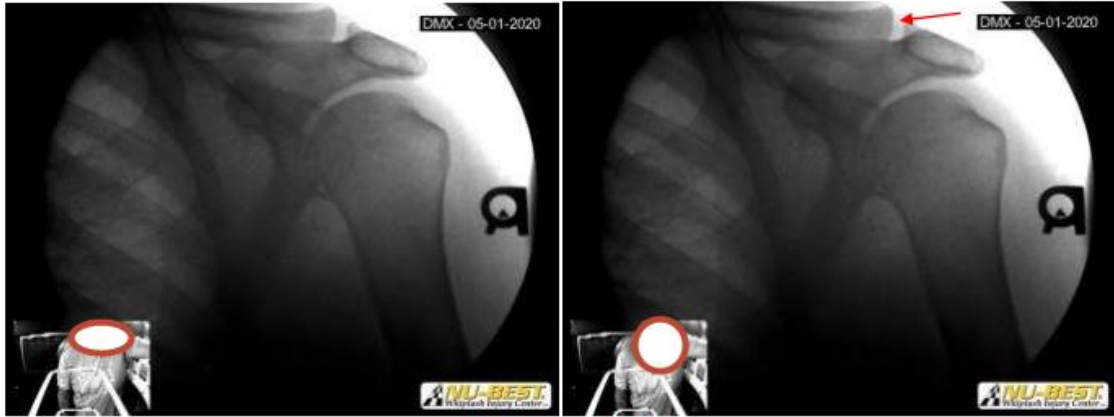

AP neutral view right