

**Digital Motion X-ray
Right Knee**

I. Neutral lateral projection for the knee: Shows evidence of arthritic changes of proximal tibia. There is evidence of two bony fragments on the anterior tibia plateau.



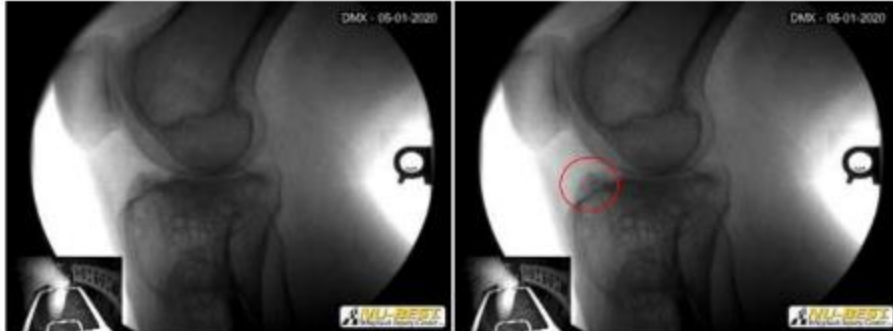

Neutral lateral projection



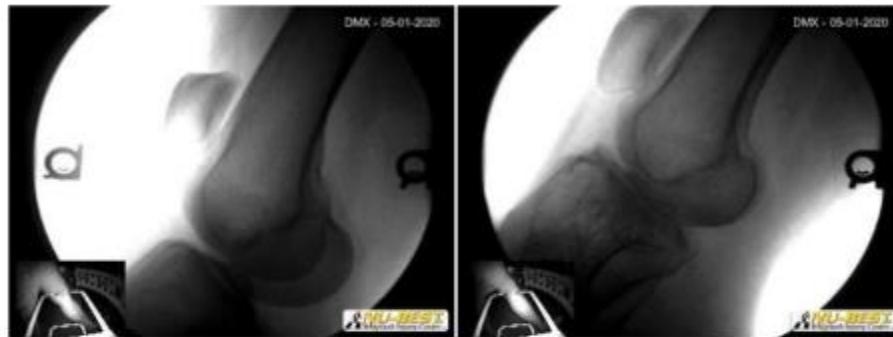

Left lateral extension projection

Right Lateral extension projection



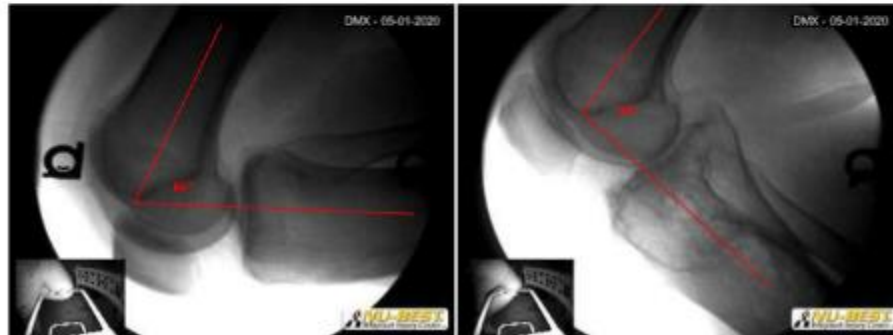

Left lateral flexion projection

Right Lateral Flexion Projection