

Digital Motion X-ray  
Right Ankle

1. Neutral lateral projection: Shows evidence of fracture of talus.



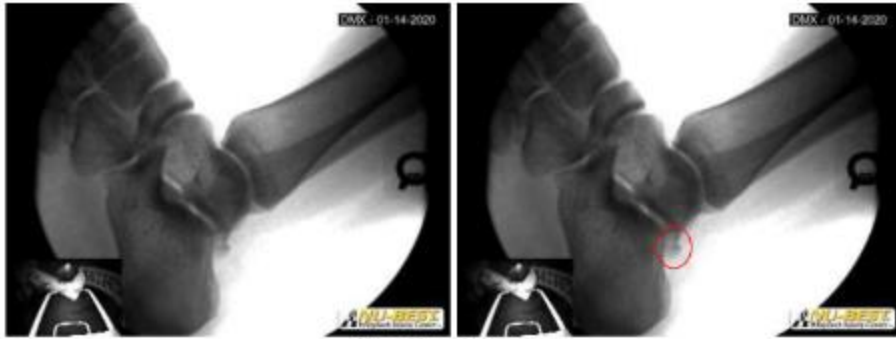

Neutral lateral projection